

Communication

Management of Patellar Chondral Defects with Autologous Matrix Induced Chondrogenesis (AMIC) Compared to Microfractures: A Four Years Follow-Up Clinical Trial

Filippo Migliorini ¹  , Jörg Eschweiler ¹, Nicola Maffulli ^{2,3,4,*}  , Arne Driessen ¹  , Björn Rath ^{1,5}, Markus Tingart ¹ and Hanno Schenker ¹

¹ Department of Orthopedics and Trauma Surgery, University Clinic Aachen, RWTH Aachen University Clinic, 52064 Aachen, Germany; miglorini.md@gmail.com (F.M.); joeschweiler@ukaachen.de (J.E.); adriessen@ukaachen.de (A.D.); Bjoern.Rath@klinikum-wegr.at (B.R.); mtingart@ukaachen.de (M.T.); hschenker@ukaachen.de (H.S.)

² Department of Medicine, Surgery and Dentistry, University of Salerno, Via S. Allende, 84081 Baronissi (SA), Italy

³ School of Pharmacy and Bioengineering, Keele University School of Medicine, Thornburrow Drive, Stoke-on-Trent ST4 7QB, UK

⁴ Centre for Sports and Exercise Medicine, Barts and the London School of Medicine and Dentistry, Queen Mary University of London, Mile End Hospital, 275 Bancroft Road, London E1 4DG, UK

⁵ Department of Orthopedics, Klinikum Wels-Grieskirchen, A-4600 Wels, Austria

* Correspondence: n.maffulli@qmul.ac.uk



Citation: Migliorini, F.; Eschweiler, J.; Maffulli, N.; Driessen, A.; Rath, B.; Tingart, M.; Schenker, H. Management of Patellar Chondral Defects with Autologous Matrix Induced Chondrogenesis (AMIC) Compared to Microfractures: A Four Years Follow-Up Clinical Trial. *Life* **2021**, *11*, 141. <https://doi.org/10.3390/life11020141>

Academic Editor: Michael Tanzer

Received: 1 February 2021

Accepted: 10 February 2021

Published: 13 February 2021

Publisher's Note: MDPI stays neutral with regard to jurisdictional claims in published maps and institutional affiliations.



Copyright: © 2021 by the authors. Licensee MDPI, Basel, Switzerland. This article is an open access article distributed under the terms and conditions of the Creative Commons Attribution (CC BY) license (<https://creativecommons.org/licenses/by/4.0/>).

Abstract: Introduction: Evidence on the management of chondral defects of the patella arises from studies in which the patellofemoral joint was treated together with the femorotibial joint and primary and revision settings. Furthermore, the superiority of Autologous Matrix Induced Chondrogenesis (AMIC) over microfractures (MFx) for patellar chondral defects is uncertain. Therefore, the present study compared primary isolated AMIC versus MFx for focal unipolar chondral defects of the patellar facet joints at midterm follow-up. Methods: Patients undergoing AMIC or isolated MFx surgery for borderline-sized focal unipolar chondral defects of the patellar facet joints were followed at our institution. All surgeries were performed in the same fashion by experienced surgeons. A parapatellar arthrotomy was adopted in all surgeries. The outcomes of interest were: Visual Analogic Scale (VAS), Tegner Activity Scale, International Knee Documentation Committee (IKDC), and the Lysholm scores. The Magnetic Resonance Observation of Cartilage Repair Tissue (MOCART) was assessed by a blinded radiologist, who had not been involved in the clinical management of the patients. Results: 38 patients were enrolled in the present study: 27 underwent AMIC, and 11 MFx. The mean follow-up was 45.1 months. The mean age of the patients at baseline was 34.5 years. The mean size of the defect was 2.6 cm². The MFx cohort experienced a shorter length of the hospitalization ($P = 0.008$). There was no difference in terms of follow-up and previous symptoms duration, mean age, sex, side, defect size, and BMI. At last follow-up, the AMIC cohort reported greater IKDC ($P = 0.01$), Lysholm ($P = 0.009$), and Tegner ($P = 0.02$), along with a low rate of failure ($P = 0.02$). VAS was lower in the AMIC group ($P = 0.002$). No difference was found in the MOCART score ($P = 0.09$), rates of revision ($P = 0.06$), and arthroplasty ($P = 0.2$). Conclusion: The AMIC procedure achieves greater IKDC and Lysholm score, and a significant reduction of the VAS score in the management of patellar chondral defects. The Tegner scale demonstrated greater activity after AMIC procedure. Finally, the AMIC group evidenced a lower rate of failure. Similarity was found on MOCART score, rates of revision, and arthroplasty between the two procedures.

Keywords: knee; patella; autologous matrix induced chondrogenesis; AMIC; microfractures; chondral defects; management

1. Introduction

Symptomatic focal chondral defects of the patella are common [1,2]. If left untreated, they can lead to early osteoarthritis [3]. Several surgical approaches have been proposed to manage chondral defects [4–9]. Microfractures (MFx) is cost-effective and has been largely used to manage smaller chondral defects [4,5]. Autologous chondrocyte implantation (ACI) techniques evolved from the periosteal patch (pACI), to chondral patch (cACI), to third generation procedures named matrix-induced ACI (mACI) [2,10–12]. Irrespective of the generation, ACI requires harvesting, external chondrocyte expansion, and a second stage surgery for re-implantation [13–15]. The superiority of ACI compared to MFx is still controversial [16–18]. Autologous Matrix-Induced Chondrogenesis (AMIC) avoids cartilage harvest and external expansion and is performed in a single surgical session [19,20]. Differently to ACI, which requires expanded autologous chondrocytes, AMIC exploits the potential of bone marrow-derived mesenchymal stem cells [21,22]. Isolated AMIC for chondral defects of the patella joint surface in a primary setting has been poorly investigated. Evidence on the management of chondral defects of the patella mainly arises from studies in which the patellofemoral joint was treated together with the femorotibial joint, and primary and revision settings were mixed [23–26]. Especially for borderline sized defects, the superiority of AMIC with respect to MFx for patellar defects is uncertain. The present study compared primary isolated AMIC versus MFx for focal unipolar chondral defects of the patellar facet joints at midterm follow-up.

2. Material and Methods

2.1. Patients Recruitment

The present study was conducted according to the Consolidated Standards of Reporting Trials: the CONSORT statement [27]. This study was conducted in the Department of Orthopaedic Surgery of the RWTH University Hospital of Aachen between 2012 and 2020. All patients undergoing primary isolated AMIC or MFx for focal unipolar chondral defects of the patellar facet joints were consecutively enrolled. The inclusion criteria were: (1) symptomatic patellar chondral defect, (2) isolated focal defect sized 1.5 to 3.5 cm², and (3) MRI evidence (Figure 1). The exclusion criteria were: (1) bilateral lesions, (2) multifocal lesions, (2) previous knee surgeries, (5) patellofemoral instability or history of dislocations, (6) lateral patellar compression syndrome, (7) any bone deformity, (8) radiographic evidence of osteoarthritis, and (7) any other relevant pathology that can influence the study. Suitable patients were asked to participate in this study pre-operatively. Patients were informed about pros and cons of both techniques, and they were free to choose between AMIC or MFx. In 2020, all patients were invited to participate in the present study, which was approved and registered by the ethics committee of the RWTH University of Aachen (project ID EK 438-20) and was performed according to the principles expressed in the Declaration of Helsinki. All patients were able to understand the nature of their treatment and provided written consent to use their clinical and imaging data for research purposes.

2.2. Surgical Technique

All the surgeries were performed in the same fashion by two experienced surgeons according to a previous report [28]. Briefly, preliminary arthroscopy was performed through traditional anteromedial and anterolateral portals. Debridement and curettage of the non-viable tissues surrounding the lesion were performed. MFx to a depth of 4 mm were performed using a 65° and 90° pick. In those patients who underwent AMIC, a mini medial parapatellar approach was performed. The perforation of the subchondral bone was performed with a 40° pick or a 1.2/1.4 mm Kischer wire under constant irrigation. An aluminum template was trimmed according to the defect. A type I/III porcine resorbable collagen membrane was used in all procedures (Chondro-Gide, Geistlich Pharma AG, Wolhusen, Switzerland). The membrane was trimmed according to the aluminum template to slightly undersize the defect to avoid displacement. The membrane was hydrated in a saline solution and placed into the lesion and attached with fibrin glue. The stability of the

membrane was checked by repeatedly flexing and extending the knee. The rehabilitation process was performed according to our previous study [29].

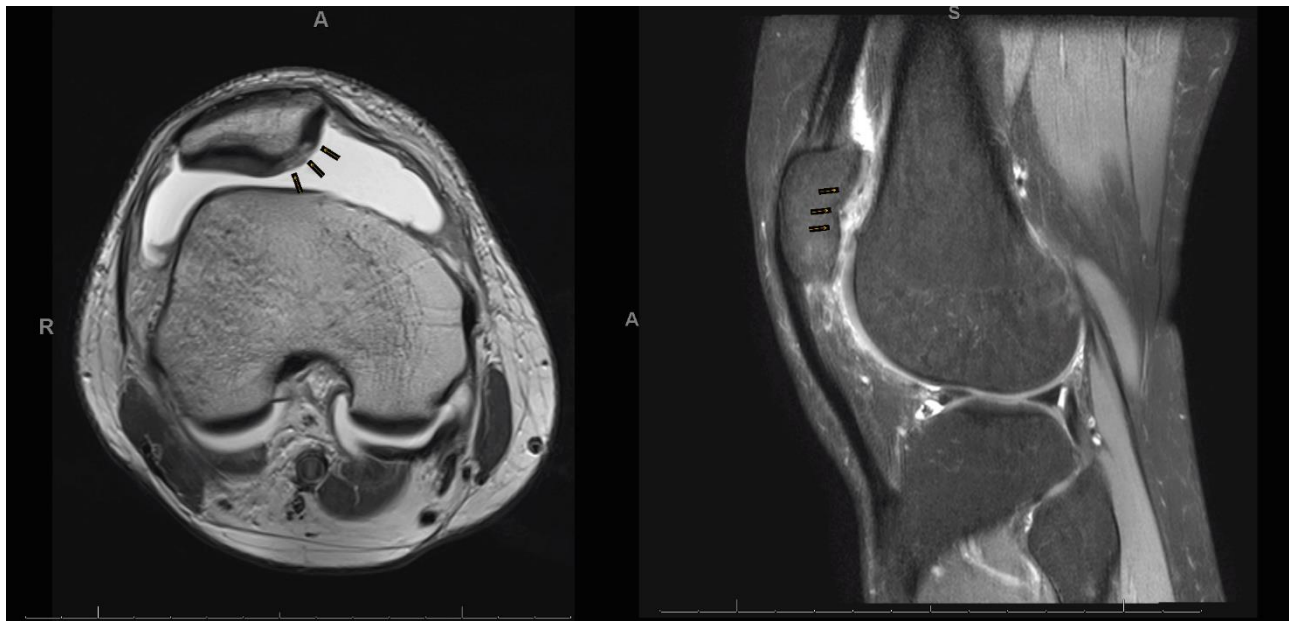

Figure 1. MRI of a focal chondral defect of the patella.

2.3. Outcomes of Interest

On admission, the following data were recorded: age, gender, side, area of defect, BMI (Kg/m^2), symptoms duration prior to surgery, and length of hospital stay. The primary outcomes of interest were to compare clinical findings using patient reported outcomes measures (PROMs) and complications of both groups. The secondary outcomes of interest were to compare MRI findings according to the Magnetic Resonance Observation of Cartilage Repair Tissue (MOCART) score [30]. At last follow-up, patients performed independently the following scores: Visual Analog Scale (VAS) [31], Tegner Activity Scale [32], International Knee Documentation Committee (IKDC) [33], and the Lysholm [34] scores. Data concerning the rate of complications (failure, revision, arthroplasty, delamination, hypertrophy) and additional procedures were also collected. Failure was defined as persistent pain that affected negatively the quality of life and limited the participation to recreational activities. The MOCART score was performed by a blinded radiologist, who had not been involved in the clinical management of the patients.

2.4. Statistical Analysis

All statistical analyses were performed using the software IBM SPSS version 25. Continuous data were analysed using the mean difference (MD), while dichotomic data with odd ratio (OR) effect measures for parametric data. The *T*-test and χ^2 tests were performed, respectively, with values of $P < 0.05$ considered statistically significant. The confidence interval (CI) was set at 95% in all comparisons.

3. Results

3.1. Recruitment Process

A total of 76 patients were initially screened. Of them, 25 were not eligible: kissing lesions ($N = 1$), bilateral lesions ($N = 1$), multiple lesions ($N = 5$), previous knee surgeries ($N = 14$), metabolic bone disease ($N = 1$), and patellofemoral instability or history of dislocations ($N = 3$). Fifty-one patients were available and operated: 32 underwent AMIC and 19 microfractures. At last follow-up, five patients who had undergone AMIC and eight microfractures were not available. Eventually, 38 patients were enrolled in the present

study: 27 underwent AMIC, and 11 MFx. The diagram of the recruitment process is shown in Figure 2.

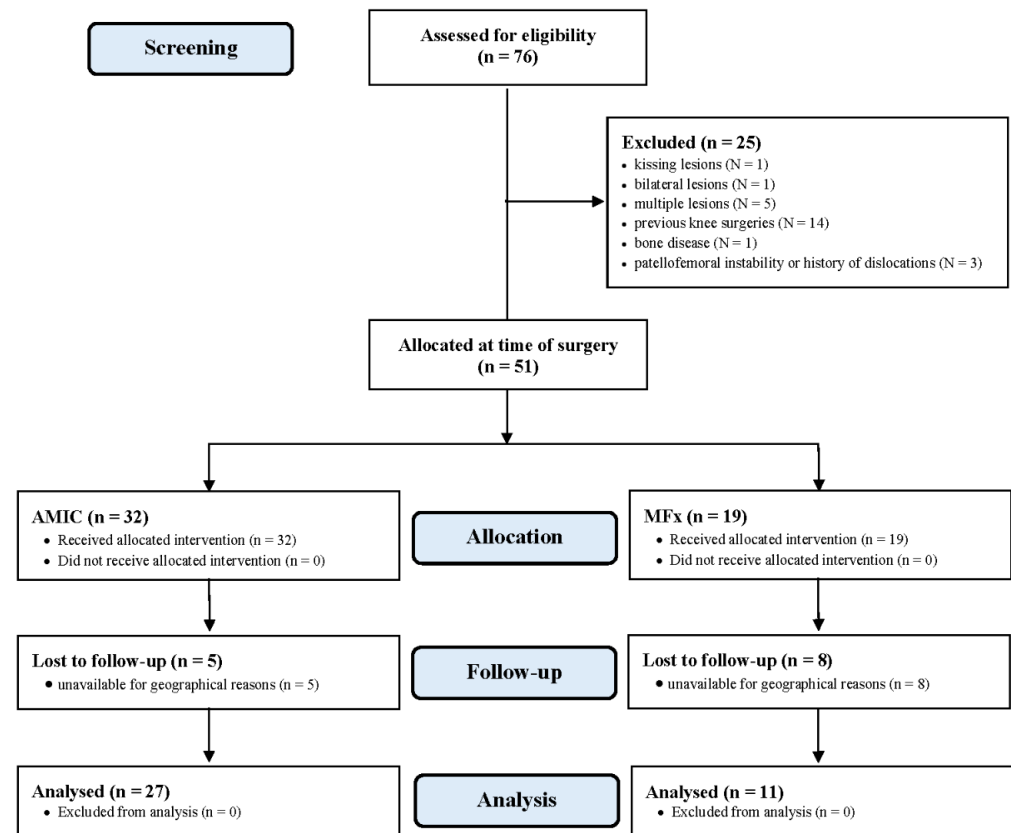

Figure 2. Diagram of the recruitment process.

3.2. Patients Demographics

The mean length of the follow-up was 45.1 months. The mean age of the patients at baseline was 34.5 years. The mean size of the defect was 2.6 cm² (1.1 to 3.0). Fifty percent (19 of 38 patients) were women, and in 61% (23 of 38) of patients the right side was affected. The MFx cohort evidenced a shorter length of hospitalization ($P = 0.008$). There was no difference in terms of follow-up and previous symptoms duration, mean age, sex, side, defect size, and BMI. Demographic data of the patients are shown in Table 1.

Table 1. Demographic data of the patients (n.s.: not significant).

Endpoint	AMIC (n = 27)	MFx (n = 11)	P
Follow-up (months)	45.1 ± 22.9	49.1 ± 33.7	n.s.
Mean age	35.8 ± 14.5	31.4 ± 11.3	n.s.
Sex (female)	48% (13 of 27)	55% (6 of 11)	n.s.
Side (leg)	59% (16 of 27)	58% (7 of 11)	n.s.
Side (joint)			
Medial facet	48% (13 of 27)	72% (8 of 27)	
Lateral facet	52% (14 of 27)	28% (3 of 27)	
Symptoms duration (months)	68.7 ± 78.4	71.4 ± 83.3	n.s.
Hospitalization (days)	2.8 ± 1.1	1.8 ± 0.7	0.008
Area of defect (cm ²)	2.7 ± 1.6	2.5 ± 0.6	n.s.
BMI (kg/m ²)	26.9 ± 5.2	25.1 ± 3.4	n.s.

3.3. Outcomes of Interest

At last follow-up, the AMIC cohort reported greater IKDC ($P = 0.01$), Lysholm ($P = 0.009$), and Tegner ($P = 0.02$). VAS was lower in the AMIC group ($P = 0.002$). No

difference was found in the MOCART score ($P = 0.09$). These results are shown in greater detail in Table 2.

Table 2. Main results at last follow-up.

Endpoint	AMIC (n = 27)	MFx (n = 11)	95% CI	MD	P
IKDC	89.3 ± 16.4	74.9 ± 11.5	3.375 to 25.425	14.4	0.01
Lysholm	89.6 ± 10.5	78.1 ± 14.0	3.100 to 19.900	11.5	0.009
MOCART	70.0 ± 17.3	58.8 ± 18.9	1.683 to 24.083	11.2	0.09
VAS (0–10)	1.3 ± 0.7	2.5 ± 1.5	1.918 to 0.482	1.2	0.002
Tegner	5.0 ± 1.7	3.5 ± 1.9	0.225 to 2.775	1.5	0.02

3.4. Complication

The AMIC group reported a lower rate of failure ($P = 0.02$). No difference was found in the rates of revision ($P = 0.06$) and arthroplasty ($P = 0.2$). No delamination or hypertrophy were reported at the last follow-up. These results are shown in greater detail in Table 3.

Table 3. Complications: rate of revision, arthroplasty, and failure.

Endpoint	AMIC (n = 27)	MFx (n = 11)	OR	95% CI	P
Revision	4% (1 of 27)	27% (3 of 11)	0.103	0.0093 to 1.1282	0.06
Arthroplasty	0% (0 of 27)	9% (1 of 11)	0.1273	0.0048 to 3.3780	0.2
Failure	4% (1 of 27)	36% (4 of 11)	0.067	0.0065 to 0.7022	0.02

4. Discussion

According to the main findings of the present study, for patellar chondral defects, AMIC achieves greater IKDC and Lysholm score, along with a significant reduction of the VAS score. The Tegner scale demonstrated greater sporting activity after AMIC. Finally, the patients in the AMIC group experienced lower rate of failure. Similarity was found on MOCART score, rates of revision, and arthroplasty between the two procedures.

Up to 60% of patients undergoing knee arthroscopy evidence chondral defect [35]. Of them, up to 37% are located in the patellar facets [36–39]. Previous studies concerning patients treated for patellar chondral defects with autologous chondrocyte implantation (ACI) reported acceptable clinical results [35,40–47]. However, in these studies the patellofemoral joint was mainly treated along with the femorotibial joint, and primary and revision settings were not considered separately [23–26]. Tradati et al. [48] recently published a retrospective survey including 14 patients who underwent primary AMIC for isolated patellar defects. At a mean of 68.2 months follow-up, 78% of patients rated their outcomes as excellent [48]. They evidenced a statistically significant increase of the Tegner, Kuajala, and IKDC scores [48]. We were unable to identify other studies which compared AMIC vs. MFx for primary isolated chondral defect of the patella. MFx is suggested for chondral defect sized up to 2.5 cm², while AMIC has been proposed for bigger defects [5,19–22,49–52]. The present cohort of patients had a mean size of 2.6 cm², which can be considered borderline. The choice between AMIC rather than MFx in these patients can be questionable. MFx requires shorter surgical duration, can be performed arthroscopically, and allows quicker recovery. These features make MFx of special interest, also in patients with borderline size area of the defect. However, this study demonstrated that AMIC can be preferred over MFx for patients with a mean defect size of 2.6 cm². The resorbable membrane we employed in all surgeries (ChondroGide) promotes the formation of the blood clot, which is rich in bone marrow-derived mesenchymal stem cells [24]. The bilayer structure of the membrane allows migration and proliferation of cells on its internal porous side, providing protection from the knee cavity through its external compact layer.

The patellofemoral joint is complex, with intricate architecture and biomechanics. Chondral defects of the patella are often secondary to malalignment and instability syndromes, which make their treatment very challenging [53,54]. In patients with patellar chondral

defects, pathoanatomical tissue morphology predisposing to patellofemoral instability (PFI) must be investigated [55,56]. Chondral defects are common in patients who experienced a patellar dislocation, [57–62]. Up to 96% of patients after patellar dislocation experience chondral damages [63–66]. Surgeons must be aware of previous patellar dislocations or potential subluxations. Evaluation of possible varus or valgus deformity and of the result of the apprehension test are mandatory [67,68]. Trochlear dysplasia, Install-Salvati ratio ranging from 1.0 and 1.2, and tibial tubercle-trochlear groove (TT-TG) greater than 22 mm also have been evaluated [69,70]. Another cause of persistent pain and possible chondral damage is the lateral patellar compression syndrome (LPCS) [71,72]. LPCS presents shortened and tightened lateral retinacular combined with lateral patellar tilt, with overload of the lateral patellar articular compartment and patellar mal-tracking [73–75]. Isolated lateral retinacular release or lateral retinacular lengthening are indicated for LPCS [76–82], restoring patellar tracking, and preserving the surfaces from further degeneration [83,84]. Further, femoral anteversion, generalized ligament laxity, and patellar hypermotility may represent other underlying causes of chondral defect [85,86] and should also be evaluated before planning surgery. It is important during clinical examination to evaluate these aforementioned risk factors. Indeed, for these patients, it would be recommended to combine AMIC with proximal or a distal realignment procedure to address the underlying cause of chondral damage.

This study has several limitations. Patients were not randomised and not blinded to the treatment received. The limited number of the patients included in the present investigation may limit the ability to detect uncommon complications. The 13 patients who did not attend the last follow-up were contacted telephonically and declared themselves satisfied but unavailable to attend for assessment for geographical reasons. Studies involving larger population and longer follow-ups are required. In the present study, the histological features of cartilage regeneration were not evaluated and the morphological appearance was assessed qualitatively through the MOCART score. However, the quality of the morphological assessment of the MOCART score is controversial. Previous studies evidenced that its potential to predict clinical outcome is limited [87,88]. The strict eligibility criteria, along with the good comparability between the two groups are however important strengths of this study. Experienced surgeons performed the procedures in a standardized fashion, with no preference of one over the other technique. Postoperative cares and rehabilitation protocols were highly standardized, thus representing further important strengths of the present study.

5. Conclusions

AMIC procedure achieves greater IKDC and Lysholm score, along with a significant reduction of the VAS score as management of patellar chondral defects. The Tegner scale demonstrated greater activity after AMIC procedure. Finally, the AMIC group evidenced lower rate of failure. Similarity was found on MOCART score, rates of revision, and arthroplasty between AMIC and MFx.

Author Contributions: Conceptualization F.M.; Methodology F.M.; Software F.M.; Validation N.M., M.T., B.R.; Formal Analysis F.M.; Resources F.M.; Data Curation F.M.; Writing—Original Draft Preparation F.M.; Writing—Review & Editing N.M., B.R., M.T.; Visualization F.M., N.M., B.R., M.T., A.D., J.E., H.S.; Supervision M.T.; Project Administration J.E. All authors have read and agreed to the published version of the manuscript.

Funding: No external source of funding was used.

Institutional Review Board Statement: This study was approved by the Ethics Committee of the Medical Faculty of the RWTH University of Aachen (project ID EK 438-20).

Informed Consent Statement: All patients provided written consent to use their clinical and imaging data for research purposes.

Data Availability Statement: The data presented in this study are available in this article.

Acknowledgments: We would like to thank Nadja Sippel for her contribution in this study.

Conflicts of Interest: The authors declare that they have no conflict of interest.

References

1. Aroen, A.; Loken, S.; Heir, S.; Alvik, E.; Ekeland, A.; Granlund, O.G.; Engebretsen, L. Articular cartilage lesions in 993 consecutive knee arthroscopies. *Am. J. Sports Med.* **2004**, *32*, 211–215. [\[CrossRef\]](#)
2. Migliorini, F.; Berton, A.; Salvatore, G.; Candela, V.; Khan, W.; Longo, U.G.; Denaro, V. Autologous Chondrocyte Implantation and Mesenchymal Stem Cells for the Treatments of Chondral Defects Of The Knee- A Systematic Review. *Curr. Stem Cell Res. Ther.* **2020**, *15*, 547–556. [\[CrossRef\]](#) [\[PubMed\]](#)
3. Heir, S.; Nerhus, T.K.; Rotterud, J.H.; Loken, S.; Ekeland, A.; Engebretsen, L.; Aroen, A. Focal cartilage defects in the knee impair quality of life as much as severe osteoarthritis: A comparison of knee injury and osteoarthritis outcome score in 4 patient categories scheduled for knee surgery. *Am. J. Sports Med.* **2010**, *38*, 231–237. [\[CrossRef\]](#)
4. Filardo, G.; Kon, E.; Berruto, M.; Di Martino, A.; Patella, S.; Marcheggiani Muccioli, G.M.; Zaffagnini, S.; Marcacci, M. Arthroscopic second generation autologous chondrocytes implantation associated with bone grafting for the treatment of knee osteochondritis dissecans: Results at 6 years. *Knee* **2012**, *19*, 658–663. [\[CrossRef\]](#)
5. Bertho, P.; Pauvert, A.; Poudroux, T.; Robert, H. Treatment of large deep osteochondritis lesions of the knee by autologous matrix-induced chondrogenesis (AMIC): Preliminary results in 13 patients. *Orthop. Traumatol. Surg. Res.* **2018**, *104*, 695–700. [\[CrossRef\]](#) [\[PubMed\]](#)
6. Aae, T.F.; Randsborg, P.H.; Luras, H.; Aroen, A.; Lian, O.B. Microfracture is more cost-effective than autologous chondrocyte implantation: A review of level 1 and level 2 studies with 5 year follow-up. *Knee Surg. Sports Traumatol. Arthrosc.* **2018**, *26*, 1044–1052. [\[CrossRef\]](#)
7. El-Rashidy, H.; Villacis, D.; Omar, I.; Kelikian, A.S. Fresh osteochondral allograft for the treatment of cartilage defects of the talus: A retrospective review. *J. Bone Jt. Surg. Am.* **2011**, *93*, 1634–1640. [\[CrossRef\]](#) [\[PubMed\]](#)
8. Behrens, P.; Bitter, T.; Kurz, B.; Russlies, M. Matrix-associated autologous chondrocyte transplantation/implantation (MACT/MACI)—5-year follow-up. *Knee* **2006**, *13*, 194–202. [\[CrossRef\]](#)
9. Basad, E.; Wissing, F.R.; Fehrenbach, P.; Rickert, M.; Steinmeyer, J.; Ishaque, B. Matrix-induced autologous chondrocyte implantation (MACI) in the knee: Clinical outcomes and challenges. *Knee Surg. Sports Traumatol. Arthrosc.* **2015**, *23*, 3729–3735. [\[CrossRef\]](#) [\[PubMed\]](#)
10. Basad, E.; Ishaque, B.; Bachmann, G.; Sturz, H.; Steinmeyer, J. Matrix-induced autologous chondrocyte implantation versus microfracture in the treatment of cartilage defects of the knee: A 2-year randomised study. *Knee Surg. Sports Traumatol. Arthrosc.* **2010**, *18*, 519–527. [\[CrossRef\]](#)
11. Bartlett, W.; Skinner, J.A.; Gooding, C.R.; Carrington, R.W.; Flanagan, A.M.; Briggs, T.W.; Bentley, G. Autologous chondrocyte implantation versus matrix-induced autologous chondrocyte implantation for osteochondral defects of the knee: A prospective, randomised study. *J. Bone Jt. Surg. Br.* **2005**, *87*, 640–645. [\[CrossRef\]](#)
12. Shimozono, Y.; Hurley, E.T.; Nguyen, J.T.; Deyer, T.W.; Kennedy, J.G. Allograft Compared with Autograft in Osteochondral Transplantation for the Treatment of Osteochondral Lesions of the Talus. *J. Bone Jt. Surg. Am.* **2018**, *100*, 1838–1844. [\[CrossRef\]](#)
13. Siebold, R.; Suezer, F.; Schmitt, B.; Trattng, S.; Essig, M. Good clinical and MRI outcome after arthroscopic autologous chondrocyte implantation for cartilage repair in the knee. *Knee Surg. Sports Traumatol. Arthrosc.* **2018**, *26*, 831–839. [\[CrossRef\]](#)
14. Niemeyer, P.; Laute, V.; Zinser, W.; Becher, C.; Kolombe, T.; Fay, J.; Pietsch, S.; Kuzma, T.; Widuchowski, W.; Fickert, S. A Prospective, Randomized, Open-Label, Multicenter, Phase III Noninferiority Trial to Compare the Clinical Efficacy of Matrix-Associated Autologous Chondrocyte Implantation with Spheroid Technology Versus Arthroscopic Microfracture for Cartilage Defects of the Knee. *Orthop. J. Sports Med.* **2019**, *7*, 2325967119854442. [\[CrossRef\]](#)
15. Saris, D.B.; Vanlauwe, J.; Victor, J.; Almqvist, K.F.; Verdonk, R.; Bellemans, J.; Luyten, F.P. Treatment of symptomatic cartilage defects of the knee: Characterized chondrocyte implantation results in better clinical outcome at 36 months in a randomized trial compared to microfracture. *Am. J. Sports Med.* **2009**, *37*, 10S–19S. [\[CrossRef\]](#) [\[PubMed\]](#)
16. Van Assche, D.; Staes, F.; Van Caspel, D.; Vanlauwe, J.; Bellemans, J.; Saris, D.B.; Luyten, F.P. Autologous chondrocyte implantation versus microfracture for knee cartilage injury: A prospective randomized trial, with 2-year follow-up. *Knee Surg. Sports Traumatol. Arthrosc.* **2010**, *18*, 486–495. [\[CrossRef\]](#)
17. Vasiliadis, H.S.; Wasiak, J.; Salanti, G. Autologous chondrocyte implantation for the treatment of cartilage lesions of the knee: A systematic review of randomized studies. *Knee Surg. Sports Traumatol. Arthrosc.* **2010**, *18*, 1645–1655. [\[CrossRef\]](#) [\[PubMed\]](#)
18. Gotze, C.; Nieder, C.; Felder, H.; Migliorini, F. AMIC for Focal Osteochondral Defect of the Talar Shoulder. *Life* **2020**, *10*, 328. [\[CrossRef\]](#)
19. De Girolamo, L.; Schonhuber, H.; Vigano, M.; Bait, C.; Quaglia, A.; Thiebat, G.; Volpi, P. Autologous Matrix-Induced Chondrogenesis (AMIC) and AMIC Enhanced by Autologous Concentrated Bone Marrow Aspirate (BMAC) Allow for Stable Clinical and Functional Improvements at up to 9 Years Follow-Up: Results from a Randomized Controlled Study. *J. Clin. Med.* **2019**, *8*, 392. [\[CrossRef\]](#) [\[PubMed\]](#)
20. Schiavone Panni, A.; Del Regno, C.; Mazzitelli, G.; D'Apolito, R.; Corona, K.; Vasso, M. Good clinical results with autologous matrix-induced chondrogenesis (Amic) technique in large knee chondral defects. *Knee Surg. Sports Traumatol. Arthrosc.* **2018**, *26*, 1130–1136. [\[CrossRef\]](#)

21. Schagemann, J.; Behrens, P.; Paech, A.; Riepenhof, H.; Kienast, B.; Mittelstadt, H.; Gille, J. Mid-term outcome of arthroscopic AMIC for the treatment of articular cartilage defects in the knee joint is equivalent to mini-open procedures. *Arch. Orthop. Trauma Surg.* **2018**, *138*, 819–825. [\[CrossRef\]](#)
22. Volz, M.; Schaumburger, J.; Frick, H.; Grifka, J.; Anders, S. A randomized controlled trial demonstrating sustained benefit of Autologous Matrix-Induced Chondrogenesis over microfracture at five years. *Int. Orthop.* **2017**, *41*, 797–804. [\[CrossRef\]](#) [\[PubMed\]](#)
23. Anders, S.; Volz, M.; Frick, H.; Gellissen, J. A Randomized, Controlled Trial Comparing Autologous Matrix-Induced Chondrogenesis (AMIC(R)) to Microfracture: Analysis of 1- and 2-Year Follow-Up Data of 2 Centers. *Open Orthop. J.* **2013**, *7*, 133–143. [\[CrossRef\]](#) [\[PubMed\]](#)
24. Chung, J.Y.; Lee, D.H.; Kim, T.H.; Kwack, K.S.; Yoon, K.H.; Min, B.H. Cartilage extra-cellular matrix biomembrane for the enhancement of microfractured defects. *Knee Surg. Sports Traumatol. Arthrosc.* **2014**, *22*, 1249–1259. [\[CrossRef\]](#)
25. Sadlik, B.; Puskarczyk, M.; Kosmalka, L.; Wiewiorski, M. All-Arthroscopic Autologous Matrix-Induced Chondrogenesis-Aided Repair of a Patellar Cartilage Defect Using Dry Arthroscopy and a Retraction System. *J. Knee Surg.* **2017**, *30*, 925–929. [\[CrossRef\]](#) [\[PubMed\]](#)
26. Moher, D.; Hopewell, S.; Schulz, K.F.; Montori, V.; Gotzsche, P.C.; Devereaux, P.J.; Elbourne, D.; Egger, M.; Altman, D.G. CONSORT 2010 explanation and elaboration: Updated guidelines for reporting parallel group randomised trials. *BMJ* **2010**, *340*, c869. [\[CrossRef\]](#)
27. Benthien, J.P.; Behrens, P. The treatment of chondral and osteochondral defects of the knee with autologous matrix-induced chondrogenesis (AMIC): Method description and recent developments. *Knee Surg. Sports Traumatol. Arthrosc.* **2011**, *19*, 1316–1319. [\[CrossRef\]](#)
28. Kusano, T.; Jakob, R.P.; Gautier, E.; Magnussen, R.A.; Hoogewoud, H.; Jacobi, M. Treatment of isolated chondral and osteochondral defects in the knee by autologous matrix-induced chondrogenesis (AMIC). *Knee Surg. Sports Traumatol. Arthrosc.* **2012**, *20*, 2109–2115. [\[CrossRef\]](#) [\[PubMed\]](#)
29. Marlovits, S.; Singer, P.; Zeller, P.; Mandl, I.; Haller, J.; Trattnig, S. Magnetic resonance observation of cartilage repair tissue (MOCART) for the evaluation of autologous chondrocyte transplantation: Determination of interobserver variability and correlation to clinical outcome after 2 years. *Eur. J. Radiol.* **2006**, *57*, 16–23. [\[CrossRef\]](#)
30. Hawker, G.A.; Mian, S.; Kendzerska, T.; French, M. Measures of adult pain: Visual Analog Scale for Pain (VAS Pain), Numeric Rating Scale for Pain (NRS Pain), McGill Pain Questionnaire (MPQ), Short-Form McGill Pain Questionnaire (SF-MPQ), Chronic Pain Grade Scale (CPGS), Short Form-36 Bodily Pain Scale (SF-36 BPS), and Measure of Intermittent and Constant Osteoarthritis Pain (ICOAP). *Arthritis Care Res.* **2011**, *63*, S240–S252. [\[CrossRef\]](#)
31. Mostafaei, N.; Negahban, H.; Shaterzadeh Yazdi, M.J.; Goharpey, S.; Mehravar, M.; Pirayeh, N. Responsiveness of a Persian version of Knee Injury and Osteoarthritis Outcome Score and Tegner activity scale in athletes with anterior cruciate ligament reconstruction following physiotherapy treatment. *Physiother. Theory Pract.* **2020**, *36*, 1019–1026. [\[CrossRef\]](#)
32. Collins, N.J.; Misra, D.; Felson, D.T.; Crossley, K.M.; Roos, E.M. Measures of knee function: International Knee Documentation Committee (IKDC) Subjective Knee Evaluation Form, Knee Injury and Osteoarthritis Outcome Score (KOOS), Knee Injury and Osteoarthritis Outcome Score Physical Function Short Form (KOOS-PS), Knee Outcome Survey Activities of Daily Living Scale (KOS-ADL), Lysholm Knee Scoring Scale, Oxford Knee Score (OKS), Western Ontario and McMaster Universities Osteoarthritis Index (WOMAC), Activity Rating Scale (ARS), and Tegner Activity Score (TAS). *Arthritis Care Res.* **2011**, *63*, S208–S228. [\[CrossRef\]](#)
33. Briggs, K.K.; Lysholm, J.; Tegner, Y.; Rodkey, W.G.; Kocher, M.S.; Steadman, J.R. The reliability, validity, and responsiveness of the Lysholm score and Tegner activity scale for anterior cruciate ligament injuries of the knee: 25 years later. *Am. J. Sports Med.* **2009**, *37*, 890–897. [\[CrossRef\]](#) [\[PubMed\]](#)
34. Becher, C.; Ettinger, M.; Ezechieli, M.; Kaps, C.; Ewig, M.; Smith, T. Repair of retropatellar cartilage defects in the knee with microfracture and a cell-free polymer-based implant. *Arch. Orthop. Trauma Surg.* **2015**, *135*, 1003–1010. [\[CrossRef\]](#) [\[PubMed\]](#)
35. Curl, W.W.; Krome, J.; Gordon, E.S.; Rushing, J.; Smith, B.P.; Poehling, G.G. Cartilage injuries: A review of 31,516 knee arthroscopies. *Arthroscopy* **1997**, *13*, 456–460. [\[CrossRef\]](#)
36. Hjelle, K.; Solheim, E.; Strand, T.; Muri, R.; Brittberg, M. Articular cartilage defects in 1000 knee arthroscopies. *Arthroscopy* **2002**, *18*, 730–734. [\[CrossRef\]](#) [\[PubMed\]](#)
37. Widuchowski, W.; Lukasik, P.; Kwiatkowski, G.; Faltus, R.; Szyluk, K.; Widuchowski, J.; Koczy, B. Isolated full thickness chondral injuries. Prevalance and outcome of treatment. A retrospective study of 5233 knee arthroscopies. *Acta Chir. Orthop. Traumatol. Cech.* **2008**, *75*, 382–386.
38. Widuchowski, W.; Widuchowski, J.; Trzaska, T. Articular cartilage defects: Study of 25,124 knee arthroscopies. *Knee* **2007**, *14*, 177–182. [\[CrossRef\]](#) [\[PubMed\]](#)
39. Buda, R.; Baldassarri, M.; Perazzo, L.; Ghinelli, D.; Pagliuzzi, G. A useful combination for the treatment of patellofemoral chondral lesions: Realignment procedure plus mesenchymal stem cell-retrospective analysis and clinical results at 48 months of follow-up. *Eur. J. Orthop. Surg. Traumatol.* **2019**, *29*, 461–470. [\[CrossRef\]](#)
40. Ebert, J.R.; Fallon, M.; Smith, A.; Janes, G.C.; Wood, D.J. Prospective clinical and radiologic evaluation of patellofemoral matrix-induced autologous chondrocyte implantation. *Am. J. Sports Med.* **2015**, *43*, 1362–1372. [\[CrossRef\]](#)
41. Gomoll, A.H.; Madry, H.; Knutsen, G.; van Dijk, N.; Seil, R.; Brittberg, M.; Kon, E. The subchondral bone in articular cartilage repair: Current problems in the surgical management. *Knee Surg. Sports Traumatol. Arthrosc.* **2010**, *18*, 434–447. [\[CrossRef\]](#)

42. Macmull, S.; Jaiswal, P.K.; Bentley, G.; Skinner, J.A.; Carrington, R.W.; Briggs, T.W. The role of autologous chondrocyte implantation in the treatment of symptomatic chondromalacia patellae. *Int. Orthop.* **2012**, *36*, 1371–1377. [\[CrossRef\]](#)
43. Meyerkort, D.; Ebert, J.R.; Ackland, T.R.; Robertson, W.B.; Fallon, M.; Zheng, M.H.; Wood, D.J. Matrix-induced autologous chondrocyte implantation (MACI) for chondral defects in the patellofemoral joint. *Knee Surg. Sports Traumatol. Arthrosc.* **2014**, *22*, 2522–2530. [\[CrossRef\]](#) [\[PubMed\]](#)
44. Perdisa, F.; Filardo, G.; Sessa, A.; Busacca, M.; Zaffagnini, S.; Marcacci, M.; Kon, E. One-Step Treatment for Patellar Cartilage Defects with a Cell-Free Osteochondral Scaffold: A Prospective Clinical and MRI Evaluation. *Am. J. Sports Med.* **2017**, *45*, 1581–1588. [\[CrossRef\]](#)
45. Teo, B.J.; Buhary, K.; Tai, B.C.; Hui, J.H. Cell-based therapy improves function in adolescents and young adults with patellar osteochondritis dissecans. *Clin. Orthop. Relat. Res.* **2013**, *471*, 1152–1158. [\[CrossRef\]](#)
46. Mehl, J.; Huck, J.; Bode, G.; Hohloch, L.; Schmitt, A.; Sudkamp, N.P.; Niemeyer, P. Clinical mid- to long-term outcome after autologous chondrocyte implantation for patellar cartilage lesions and its correlation with the geometry of the femoral trochlea. *Knee* **2019**, *26*, 364–373. [\[CrossRef\]](#)
47. Tradati, D.; De Luca, P.; Maione, A.; Uboldi, F.M.; Volpi, P.; de Girolamo, L.; Berruto, M. AMIC-Autologous Matrix-Induced Chondrogenesis Technique in Patellar Cartilage Defects Treatment: A Retrospective Study with a Mid-Term Follow-Up. *J. Clin. Med.* **2020**, *9*, 1184. [\[CrossRef\]](#)
48. Gudas, R.; Kalesinskas, R.J.; Kimtys, V.; Stankevicius, E.; Toliusis, V.; Bernotavicius, G.; Smailys, A. A prospective randomized clinical study of mosaic osteochondral autologous transplantation versus microfracture for the treatment of osteochondral defects in the knee joint in young athletes. *Arthroscopy* **2005**, *21*, 1066–1075. [\[CrossRef\]](#) [\[PubMed\]](#)
49. Richter, D.L.; Schenck, R.C., Jr.; Wascher, D.C.; Treme, G. Knee Articular Cartilage Repair and Restoration Techniques: A Review of the Literature. *Sports Health* **2016**, *8*, 153–160. [\[CrossRef\]](#) [\[PubMed\]](#)
50. Smith, G.D.; Knutsen, G.; Richardson, J.B. A clinical review of cartilage repair techniques. *J. Bone Jt. Surg. Br.* **2005**, *87*, 445–449. [\[CrossRef\]](#)
51. Steinwachs, M.R.; Guggi, T.; Kreuz, P.C. Marrow stimulation techniques. *Injury* **2008**, *39*, S26–S31. [\[CrossRef\]](#)
52. Minas, T.; Bryant, T. The role of autologous chondrocyte implantation in the patellofemoral joint. *Clin. Orthop. Relat. Res.* **2005**, *436*, 30–39. [\[CrossRef\]](#) [\[PubMed\]](#)
53. Rhee, S.J.; Pavlou, G.; Oakley, J.; Barlow, D.; Haddad, F. Modern management of patellar instability. *Int. Orthop.* **2012**, *36*, 2447–2456. [\[CrossRef\]](#)
54. Migliorini, F.; Maffulli, N.; Eschweiler, J.; Quack, V.; Tingart, M.; Driessen, A. Lateral retinacular release combined with MPFL reconstruction for patellofemoral instability: A systematic review. *Arch. Orthop. Trauma Surg.* **2020**, 1–10. [\[CrossRef\]](#)
55. Migliorini, F.; Baroncini, A.; Eschweiler, J.; Tingart, M.; Maffulli, N. Interference screws vs. suture anchors for isolated medial patellofemoral ligament femoral fixation: A systematic review. *J. Sport Health Sci.* **2020**. [\[CrossRef\]](#)
56. Nomura, E.; Inoue, M. Cartilage lesions of the patella in recurrent patellar dislocation. *Am. J. Sports Med.* **2004**, *32*, 498–502. [\[CrossRef\]](#)
57. Vollnberg, B.; Koehlit, T.; Jung, T.; Scheffler, S.; Hoburg, A.; Khandker, D.; Hamm, B.; Wiener, E.; Diederichs, G. Prevalence of cartilage lesions and early osteoarthritis in patients with patellar dislocation. *Eur. Radiol.* **2012**, *22*, 2347–2356. [\[CrossRef\]](#) [\[PubMed\]](#)
58. Migliorini, F.; Driessen, A.; Quack, V.; Gatz, M.; Tingart, M.; Eschweiler, J. Surgical versus conservative treatment for first patellofemoral dislocations: A meta-analysis of clinical trials. *Eur. J. Orthop Surg. Traumatol.* **2020**, *30*, 771–780. [\[CrossRef\]](#)
59. Migliorini, F.; Driessen, A.; Quack, V.; Schenker, H.; Tingart, M.; Eschweiler, J. Patellar fixation graft via suture anchors versus tunnel techniques during isolated MPFL reconstruction for recurrent patellofemoral instability: A systematic review of the literature. *Arch. Orthop. Trauma Surg.* **2020**, *140*, 1201–1210. [\[CrossRef\]](#)
60. Diederichs, G.; Issever, A.S.; Scheffler, S. MR imaging of patellar instability: Injury patterns and assessment of risk factors. *Radiographics* **2010**, *30*, 961–981. [\[CrossRef\]](#) [\[PubMed\]](#)
61. Elias, D.A.; White, L.M.; Fithian, D.C. Acute lateral patellar dislocation at MR imaging: Injury patterns of medial patellar soft-tissue restraints and osteochondral injuries of the inferomedial patella. *Radiology* **2002**, *225*, 736–743. [\[CrossRef\]](#) [\[PubMed\]](#)
62. Guerrero, P.; Li, X.; Patel, K.; Brown, M.; Busconi, B. Medial patellofemoral ligament injury patterns and associated pathology in lateral patella dislocation: An MRI study. *Sports Med. Arthrosc. Rehabil. Ther. Technol.* **2009**, *1*, 17. [\[CrossRef\]](#) [\[PubMed\]](#)
63. Nomura, E.; Inoue, M.; Kurimura, M. Chondral and osteochondral injuries associated with acute patellar dislocation. *Arthroscopy* **2003**, *19*, 717–721. [\[CrossRef\]](#)
64. Sanders, T.G.; Paruchuri, N.B.; Zlatkin, M.B. MRI of osteochondral defects of the lateral femoral condyle: Incidence and pattern of injury after transient lateral dislocation of the patella. *AJR Am. J. Roentgenol.* **2006**, *187*, 1332–1337. [\[CrossRef\]](#)
65. Potter, H.G.; Linklater, J.M.; Allen, A.A.; Hannafin, J.A.; Haas, S.B. Magnetic resonance imaging of articular cartilage in the knee. An evaluation with use of fast-spin-echo imaging. *J. Bone Jt. Surg. Am.* **1998**, *80*, 1276–1284. [\[CrossRef\]](#) [\[PubMed\]](#)
66. Migliorini, F.; Trivellas, A.; Colarossi, G.; Eschweiler, J.; Tingart, M.; Rath, B. Single- versus double-bundle patellar graft insertion for isolated MPFL reconstruction in patients with patellofemoral instability: A systematic review of the literature. *Arch. Orthop. Trauma Surg.* **2020**, *140*, 769–776. [\[CrossRef\]](#) [\[PubMed\]](#)
67. Migliorini, F.; Trivellas, A.; Driessen, A.; Quack, V.; Tingart, M.; Eschweiler, J. Graft choice for isolated MPFL reconstruction: Gracilis versus semitendinosus. *Eur. J. Orthop. Surg. Traumatol* **2020**, *30*, 763–770. [\[CrossRef\]](#) [\[PubMed\]](#)

68. Migliorini, F.; Rath, B.; Tingart, M.; Meisen, N.; Eschweiler, J. Surgical management for recurrent patellar dislocations in skeletally immature patients. *Eur. J. Orthop. Surg. Traumatol.* **2019**, *29*, 1815–1822. [[CrossRef](#)]
69. Migliorini, F.; Rath, B.; Tingart, M.; Niewiera, M.; Eschweiler, J. Distal alignment procedures for patellofemoral instability: Comprehensive review of the literature. *Eur. J. Orthop. Surg. Traumatol.* **2019**, *29*, 1579–1588. [[CrossRef](#)] [[PubMed](#)]
70. Saper, M.G.; Shneider, D.A. Diagnosis and treatment of lateral patellar compression syndrome. *Arthrosc. Tech.* **2014**, *3*, e633–e638. [[CrossRef](#)]
71. Chen, J.B.; Chen, D.; Xiao, Y.P.; Chang, J.Z.; Li, T. Efficacy and experience of arthroscopic lateral patella retinaculum releasing through/outside synovial membrane for the treatment of lateral patellar compression syndrome. *BMC Musculoskelet. Disord.* **2020**, *21*, 108. [[CrossRef](#)]
72. Ostermeier, S.; Holst, M.; Hurschler, C.; Windhagen, H.; Stukenborg-Colsman, C. Dynamic measurement of patellofemoral kinematics and contact pressure after lateral retinacular release: An in vitro study. *Knee Surg. Sports Traumatol. Arthrosc.* **2007**, *15*, 547–554. [[CrossRef](#)]
73. Bentley, G.; Dowd, G. Current concepts of etiology and treatment of chondromalacia patellae. *Clin. Orthop. Relat. Res.* **1984**, *189*, 209–228.
74. Dzioba, R.B. Diagnostic arthroscopy and longitudinal open lateral release. A four year follow-up study to determine predictors of surgical outcome. *Am. J. Sports Med.* **1990**, *18*, 343–348. [[CrossRef](#)] [[PubMed](#)]
75. Fulkerson, J.P.; Shea, K.P. Disorders of patellofemoral alignment. *J. Bone Jt. Surg. Am.* **1990**, *72*, 1424–1429. [[CrossRef](#)] [[PubMed](#)]
76. Ficat, P. The syndrome of lateral hyperpressure of the patella. *Acta Orthop. Belg.* **1978**, *44*, 65–76. [[PubMed](#)]
77. Larson, R.L.; Cabaud, H.E.; Slocum, D.B.; James, S.L.; Keenan, T.; Hutchinson, T. The patellar compression syndrome: Surgical treatment by lateral retinacular release. *Clin. Orthop. Relat. Res.* **1978**, *134*, 158–167. [[CrossRef](#)]
78. Gecha, S.R.; Torg, J.S. Clinical prognosticators for the efficacy of retinacular release surgery to treat patellofemoral pain. *Clin. Orthop. Relat. Res.* **1990**, *253*, 203–208. [[CrossRef](#)]
79. Krompinger, W.J.; Fulkerson, J.P. Lateral retinacular release for intractable lateral retinacular pain. *Clin. Orthop. Relat. Res.* **1983**, *179*, 191–193. [[CrossRef](#)]
80. Pagenstert, G.; Wolf, N.; Bachmann, M.; Gravius, S.; Barg, A.; Hintermann, B.; Wirtz, D.C.; Valderrabano, V.; Leumann, A.G. Open lateral patellar retinacular lengthening versus open retinacular release in lateral patellar hypercompression syndrome: A prospective double-blinded comparative study on complications and outcome. *Arthroscopy* **2012**, *28*, 788–797. [[CrossRef](#)]
81. O'Neill, D.B. Open lateral retinacular lengthening compared with arthroscopic release. A prospective, randomized outcome study. *J. Bone Jt. Surg. Am.* **1997**, *79*, 1759–1769. [[CrossRef](#)]
82. Fithian, D.C.; Paxton, E.W.; Post, W.R.; Panni, A.S.; International Patellofemoral Study, G. Lateral retinacular release: A survey of the International Patellofemoral Study Group. *Arthroscopy* **2004**, *20*, 463–468. [[CrossRef](#)]
83. Mori, Y.; Fujimoto, A.; Okumo, H.; Kuroki, Y. Lateral retinaculum release in adolescent patellofemoral disorders: Its relationship to peripheral nerve injury in the lateral retinaculum. *Bull. Hosp. Jt. Dis. Orthop. Inst.* **1991**, *51*, 218–229.
84. Parikh, S.; Noyes, F.R. Patellofemoral disorders: Role of computed tomography and magnetic resonance imaging in defining abnormal rotational lower limb alignment. *Sports Health* **2011**, *3*, 158–169. [[CrossRef](#)] [[PubMed](#)]
85. Nomura, E.; Inoue, M.; Kobayashi, S. Generalized joint laxity and contralateral patellar hypermobility in unilateral recurrent patellar dislocators. *Arthroscopy* **2006**, *22*, 861–865. [[CrossRef](#)] [[PubMed](#)]
86. ASTM. ASTM International: West Conshohocken, PA, USA, 2018; Available online: www.astm.org (accessed on 27 October 2020).
87. Blackman, A.J.; Smith, M.V.; Flanagan, D.C.; Matava, M.J.; Wright, R.W.; Brophy, R.H. Correlation between magnetic resonance imaging and clinical outcomes after cartilage repair surgery in the knee: A systematic review and meta-analysis. *Am. J. Sports Med.* **2013**, *41*, 1426–1434. [[CrossRef](#)] [[PubMed](#)]
88. Shive, M.S.; Stanish, W.D.; McCormack, R.; Forriol, F.; Mohtadi, N.; Pelet, S.; Desnoyers, J.; Methot, S.; Vehik, K.; Restrepo, A. BST-CarGel(R) Treatment Maintains Cartilage Repair Superiority over Microfracture at 5 Years in a Multicenter Randomized Controlled Trial. *Cartilage* **2015**, *6*, 62–72. [[CrossRef](#)] [[PubMed](#)]